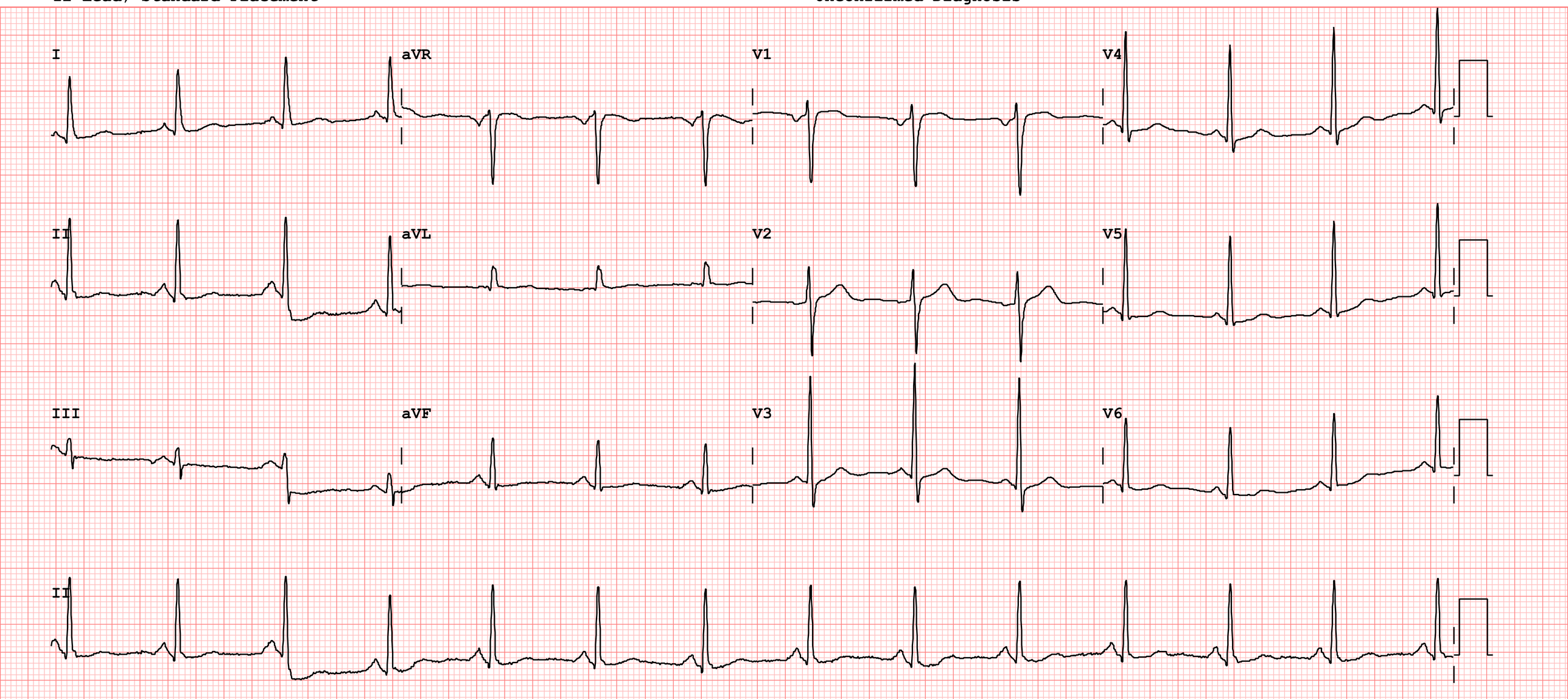
KAVIKONDALA JYAOTHI 01/05/2024 10:26:43

72 Years Female SRINIVASA HEART CENTRE,HNK,WGL.

Rate	80	. SINUS RHYTHM	normal P axis, V-rate 50- 99
RR	750	. PROBABLE LEFT ATRIAL ENLARGEMENT	P >50mS, <-0.10mV V1
PR	132	. BORDERLINE T WAVE ABNORMALITIES	T/QRS ratio < 1/20 or flat T
QRSD	84		
QT	357		
QTcB	412		
QTcF	393		
--AXIS--			
P	59		
QRS	40		
T	7		

- BORDERLINE ECG -

12 Lead; Standard Placement Unconfirmed Diagnosis



Device: Speed: 25 mm/sec Limb: 10 mm/mV Chest: 10.0 mm/mV F 60~ 0.15-150 Hz 100B CL P?